LETTER TO THE EDITOR



Open Access

Progressive alveolar echinococcosis after discontinuation of anthelmintic therapy

Michael Meilinger¹, Christina Stoeckl², Marion Pollheimer³, Peter Kern⁴, Emil C Reisinger⁵, Katharina Seeber², Robert Krause², Holger Flick^{1*} and Martin Hoenigl^{1,2*}

Abstract

We report a case of a female patient with alveolar echinococcosis (AE) who presented with progressive pulmonary and hepatic lesions and had a fatal outcome. AE affecting the liver, the lungs and the brain had been diagnosed 20 years ago and treated successfully with albendazole and stereotactic gamma knife therapy. Due to severe hair loss albendazole was stopped 14 years before presentation. Lesions had remained stable in imaging studies for at least 11 years, but then had started to progress. Lifelong anthelmintic maintenance therapy and regular follow-up may therefore be crucial in order to prevent such a dramatic clinical course.

Keywords: Alveolar echinococcosis, *Echinococcus multilocularis*, Albendazole, Anthelmintic therapy, Liposomal amphotericin B

The Case

A 49-year-old Swiss female was admitted in December 2012 with progressive dyspnoea and bilateral peripheral oedema to the Division of Pulmonology, University Hospital of Graz, Austria. Following the diagnosis of alveolar echinococcosis (AE) affecting the liver, the lungs and the brain, in 1992 treatment with mebendazole plus interferon gamma was initiated [1]. Then, in 1994, therapy was switched to albendazole and stereotactic gamma knife therapy due to progressive cerebral lesions. As the patient remained stable with minimal neurological symptoms we concluded that gamma knife radiosurgery may be an alternative for patients with cerebral AE for whom surgery is not possible [2].

After four years of stable disease anthelmintic treatment was stopped in 1998 due to severe hair loss, which was mentally unbearable for the patient. The patient did not receive anthelmintic treatment for the following 14 years. Until September 2009 the patient was followed-up monthly and then annually with pulmonary, hepatic and cerebral lesions remaining stable in follow-up imaging

²Section of Infectious Diseases and Tropical Medicine, Medical University of Graz, Auenbruggerplatz 15, 8036 Graz, Austria studies. The patient had no further complaints. After 2009 the patient was, however, lost to follow-up, and no further imaging studies were performed at our centre.

At admission in 2012 computed tomography revealed a dramatic progress of the known pulmonary bilobular lesions when compared to 2009 and a large partially calcified hepatic lesion with complete obstruction of the inferior vena cava, while cerebral lesions had remained stable in magnetic resonance imaging of the brain. According to the recommendations of the WHO-Informal Working Group on Echinococcosis, albendazole (400 mg b.i.d.) was initiated [3-5]. After four days the patient developed severe respiratory failure and was intubated. Liposomal amphotericin B (3 mg/kg daily) was added as anthelmintic salvage therapy. Despite using all technical facilities the patient died of respiratory insufficiency after 20 days at the intensive care unit. Autopsy confirmed cystic, partly calcified and centrally necrotized infiltrations of both lungs (Figure 1), the liver and the brain. Histology of the brain, the lung and the liver revealed large cystic lesions with eosinophilic brood capsules, scolices and daughter cysts. The cysts were surrounded by dense fibrovascular tissue with chronic inflammatory cells and showed a varying degree of calcification.



© 2013 Meilinger et al.; licensee BioMed Central Ltd. This is an Open Access article distributed under the terms of the Creative Commons Attribution License (http://creativecommons.org/licenses/by/2.0), which permits unrestricted use, distribution, and reproduction in any medium, provided the original work is properly cited.

^{*} Correspondence: holger.flick@klinikum-graz.at; martin.hoenigl@medunigraz.at ¹Division of Pulmonology, Department of Medicine, Medical University of Graz, Auenbruggerplatz 20, 8036 Graz, Austria

Full list of author information is available at the end of the article

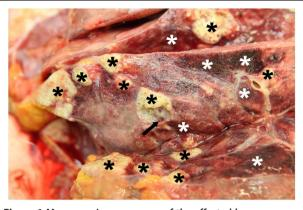

Figure 1 Macroscopic appearance of the affected lung. Cystic lesions are indicated by the arrow, the black asterices indicate calcified and the white asterices indicate hemorrhagic necrotic lesions.

Discussion

Caused by Echinococcus multilocularis, AE is endemic in Central and Eastern Europe, the Near East, Russia, China, and Japan [6,7]. Increasing annual incidence rates are reported from a number of countries, including Austria [8]. After an asymptomatic incubation period, patients typically develop a slowly progressive tumor-like destructive liver disease. Since the introduction of mebendazole in 1977 and albendazole in 1992 life expectancy has dramatically improved [9]. Ammann and colleagues previously reported a 67-year-old male patient with non-resectable AE of the liver who had been continuously treated for 13 years with mebendazole until he died due to a condition unrelated to AE. Autopsy findings were suggestive of a parasitocidal efficacy of mebendazole treatment [10]. The fact that pulmonary and hepatic lesions remained stable for at least 11 years in our patient, even though anthelmintic therapy was discontinued, suggests that intensified treatment has a huge impact on Echinococcus multilocularis. The following progression of AE with the fatal outcome, however, stands in contrast to a potential curative efficacy. To prevent such dramatic clinical courses, lifelong anthelmintic maintenance therapy and lifelong regular followup seems to be crucial [11].

Abbreviation

AE: Alveolar echinococcosis.

Competing interests

The authors declare that they have no competing interests.

Authors' contributions

HF, MM, CS, RK, ER, PK, KS and MH treated the patient and provided the clinical data; MP and MM provided autopsy photographs; MM, KS, CS, ER, RK MP and PK edited the report. HF and MH drafted the first version of the report. All authors read and approved the final manuscript.

Authors' information

Peter Kern is Chairman of the WHO Informal Working Group on Echinococcosis. Emil Reisinger is now Head of the Department of Tropical Medicine, Infectious Diseases and Nephrology, University of Rostock, Rostock, Germany. Ten years before he had been at the Medical University of Graz and was responsible for treating the patient between 1992 and 2003. All other authors are physicians at the Medical University of Graz (Section of Infectious Diseases and Tropical Medicine, Division of Pulmonology, Department of Pathology) who were involved in the case in 2012.

Acknowledgments

Authors want to acknowledge Horst Olschewski, Head of the Department of Pulmonology of the Medical University of Graz for providing fundamental funding support for this publication (publication costs). No other funding obtained for this publication.

Author details

¹ Division of Pulmonology, Department of Medicine, Medical University of Graz, Auenbruggerplatz 20, 8036 Graz, Austria. ²Section of Infectious Diseases and Tropical Medicine, Medical University of Graz, Auenbruggerplatz 15, 8036 Graz, Austria. ³Department of Pathology, Medical University of Graz, Auenbruggerplatz 25, 8036 Graz, Austria. ⁴WHO Informal Working Group on Echinococcosis, Comprehensive Infectious Diseases Center, Universitätsklinikum Ulm, Albert-Einstein-Allee 23, 89081 Ulm, Germany. ⁵Abteilung für Tropenmedizin und Infektionskrankheiten, Universitätsmedizin Rostock, Ernst-Heydemann-Str. 6, 18057 Rostock, Germany.

Received: 28 August 2013 Accepted: 26 September 2013 Published: 1 October 2013

References

- Schmid M, Samonigg H, Stoger H, Auer H, Sternthal MH, Wilders-Truschnig M, Reisinger EC: Use of interferon gamma and mebendazole to stop the progression of alveolar hydatid disease: case report. *Clin Infect Dis* 1995, 20:1543–1546.
- Schmid M, Pendl G, Samonigg H, Ranner G, Eustacchio S, Reisinger EC: Gamma knife radiosurgery and albendazole for cerebral alveolar hydatid disease. *Clin Infect Dis* 1998, 26:1379–1382.
- WHO Informal Working Group on Echinococcosis: Guidelines for treatment of cystic and alveolar echinococcosis in humans. Bull World Health Organ 1996, 74:231–242.
- Kern P: Medical treatment of echinococcosis under the guidance of good clinical practice (GCP/ICH). Parasitol Int 2006, 55(Suppl 1):273–282.
- Kern P, Wen H, Sato N, Vuitton DA, Gruener B, Shao Y, Delabrousse E, Kratzer W, Bresson-Hadni S: WHO classification of alveolar echinococcosis: principles and application. *Parasitol Int* 2006, 55(Suppl 1):283–287.
- Otero-Abad B, Torgerson PR: A systematic review of the epidemiology of echinococcosis in domestic and wild animals. *PLoS Negl Trop Dis* 2013, 7:e2249.
- Gurbadam A, Nyamkhuu D, Nyamkhuu G, Tsendjav A, Sergelen O, Narantuya B, Batsukh Z, Battsetseg G, Oyun-Erdene B, Uranchimeg B, Otgonbaatar D, Temuulen D, Bayarmaa E, Abmed D, Tsogtsaikhan S, Usukhbayar A, Smirmaul K, Gereltuya J, Ito A: Mongolian and Japanese joint conference on "echinococcosis: diagnosis, treatment and prevention in Mongolia" June 4, 2009. Parasit Vectors 2010, 3:8.
- Schneider R, Aspock H, Auer H: Unexpected increase of alveolar echincoccosis, Austria, 2011. Emerg Infect Dis 2013, 19:475–477.
- Torgerson PR, Schweiger A, Deplazes P, Pohar M, Reichen J, Ammann RW, Tarr PE, Halkik N, Mullhaupt B: Alveolar echinococcosis: from a deadly disease to a well-controlled infection. Relative survival and economic analysis in Switzerland over the last 35 years. J Hepatol 2008, 49:72–77.
- Ammann RW, Fleiner-Hoffmann A, Grimm F, Eckert J: Long-term mebendazole therapy may be parasitocidal in alveolar echinococcosis. *J Hepatol* 1998, 29:994–998.
- 11. Brunetti E, Kern P, Vuitton DA, Writing Panel for the WHO-IWGE: Expert consensus for the diagnosis and treatment of cystic and alveolar echinococcosis in humans. *Acta Trop* 2010, **114**:1–16.

doi:10.1186/1756-3305-6-287

Cite this article as: Meilinger *et al.*: **Progressive alveolar echinococcosis after discontinuation of anthelmintic therapy.** *Parasites & Vectors* 2013 **6**:287.